Axial Skeleton - Vertebrae, sternum and ribs

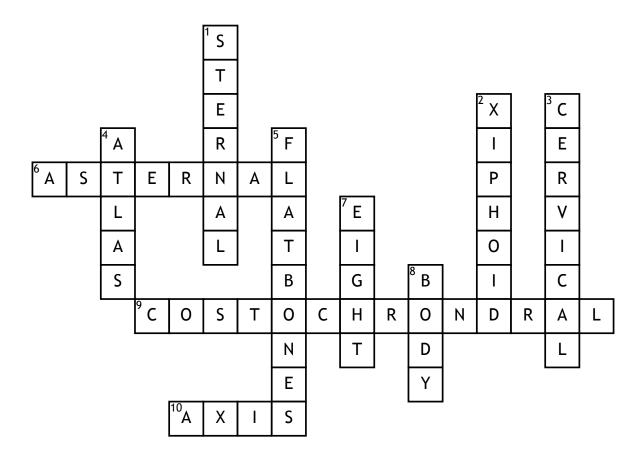

ACTOSS

- **6.** _____ ribs join together first before joining the sternum.
- **9.** The _____ junction is between the ribs and costal cartilage.
- **10.** Is the second cervical vertebra with distinguished spinous process.

<u>Down</u>

- 1. _____ ribs join directly to the sternum.
- **2.** The _____ process is the most caudal part of the sternum.

- 3. _____: the group of vertebrae that form the neck portion of the spinal column.
- **4.** _____ is the first cervical vertebra with distinguished transverse processes.
- **5.** Shape of bones that make up the sternum. (2 words)
- 7. The number of bones that make up the sternum.
- **8.** The _____ is the middle portion of the sternum.