

Name: _____

Date: _____

Anatomy and Physiology

Antecubital

Vertebral

Occipital

Calcaneal

Inguinal

Plantar

Digital

Sternal

Pelvic

Buccal

Tarsal

Carpal

Pubic

Coxal

Oral



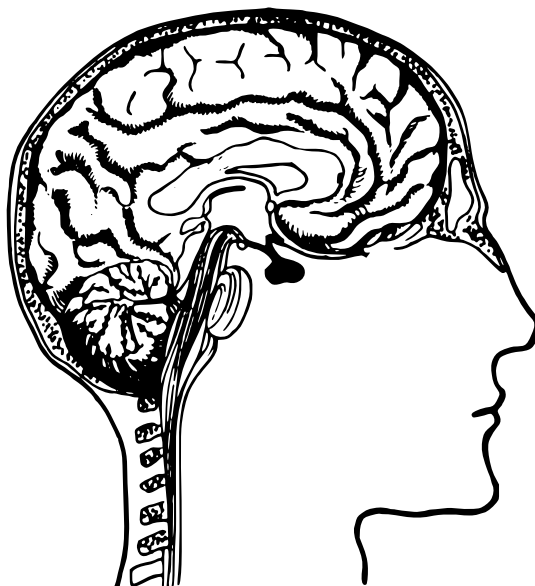

V	Y	C	R	Y	U	V	V	T	X	N	Q	W	N	L	D	U
K	C	I	D	D	K	Z	E	N	P	F	A	R	I	A	I	W
P	R	V	S	T	K	P	I	R	P	M	B	E	N	S	G	I
L	L	L	Y	Z	L	O	J	E	T	U	R	Z	G	R	I	X
A	K	E	P	L	D	J	C	T	C	E	A	G	U	A	T	X
N	N	P	U	C	Y	L	C	C	L	P	B	G	I	T	A	T
T	M	S	D	G	R	L	A	A	I	K	B	R	N	W	L	L
A	X	I	X	R	I	L	L	V	R	P	T	Q	A	Z	G	A
R	N	C	H	B	R	B	A	I	X	P	I	D	L	L	F	T
Z	Y	O	O	Q	S	S	E	L	Z	T	A	T	X	W	D	I
Y	P	B	U	R	W	T	N	Z	R	R	C	L	A	P	A	B
Q	Z	N	X	R	Y	E	A	L	N	N	O	O	E	L	L	U
S	S	Z	T	J	B	R	C	O	A	T	W	R	X	R	L	C
P	Z	K	F	F	L	N	L	D	Z	U	J	H	L	A	Y	E
C	I	B	U	P	J	A	A	A	L	Z	W	T	R	X	L	T
P	Y	Z	T	V	Z	L	C	W	T	G	Z	O	O	N	S	N
E	C	X	R	A	I	X	G	P	F	K	B	F	C	A	K	A