Name: \_\_\_\_\_

Date: \_\_\_\_\_

# Bones of the Skeleton



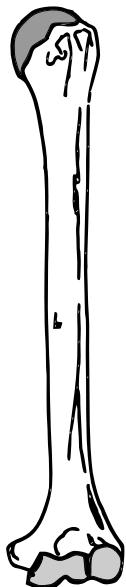

metatarsals  
metacarpals  
occipital  
zygomatic  
vertebrae  
phalanges  
sphenoid  
palatine  
parietal  
temporal  
mandible  
clavicle  
maxilla  
ischium  
scapula  
ethmoid  
frontal  
truerib  
humerus  
tarsals  
carpals  
sternum  
coccyx  
sacrum  
fibula  
radius  
pubis  
ilium  
hyoid  
atlas  
coxal  
nasal  
tibia  
femur  
axis  
ulna