Name:	Date:
-------	-------

Dermatology Crossword

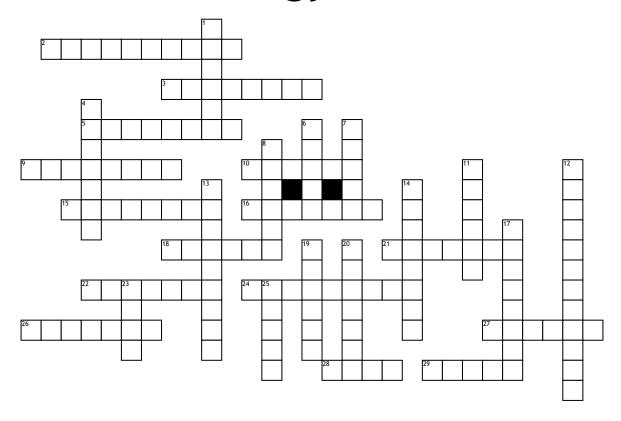

Across

- 2. Medical term for a bruise
- 3. Medical term for hair loss
- **5.** Shape of a lesion described as "coin-like" with no central clearing
- 9. An inflamed hair follicle
- **10.** A circumscribed flat skin lesion without elevation or depression
- **15.** Yellowing of the skin from increased bilirubin
- **16.** Circumscribed superficial cavity of the skin that contains purulent exudate
- **18.** A plateau-like lesion elevated above the skin surface
- **21.** red vascular lesion usually found on the skin
- **22.** Circumscribed superficial cavity of the skin containing serous fluid or blood; <1cm

- **24.** Thin, avascular and most superficial layer of the skin
- **26.** Brownish pigment, determined by genetics and increased by sunlight
- **27.** Hypertrophic scar
- **28.** A cavity within the skin containing solid or semi-solid material
- **29.** Desquamated flakes of stratum corneum, loose but adherent to the skin

<u>Down</u>

- 1. Fatty tumor
- **4.** Shape of a lesions described as "ring-like" with a central clearing
- **6.** Dried serum, blood or purulent exudate on the skin surface
- **7.** A rounded or flat-topped plaque that is fleeting (evanesces), due to localized dermal edema

- **8.** A superficial, raised, solid lesions <0.5cm in diameter
- 11. Small linear or serpiginous pathway in the epidermis caused by mites
- **12.** Linear erosions in the skin caused by scratching
- 13. A type of gland that produces sebum, or a fatty substance, onto the
- skin surface
 14. Bluish discoloration of the skin usually indicative of low tissue oxygenation
- 17. Yellow skin pigment
- 19. A raised, palpable lesion that is larger and usually deeper than a papule
- **20.** Diminution or loss of some or all layers of the skin
- 23. Heaviest organ in the body
- **25.** flat macular lesions larger than 1 cm