Name: _____

Date: _____

SKIN AND BODY MEMBRANES



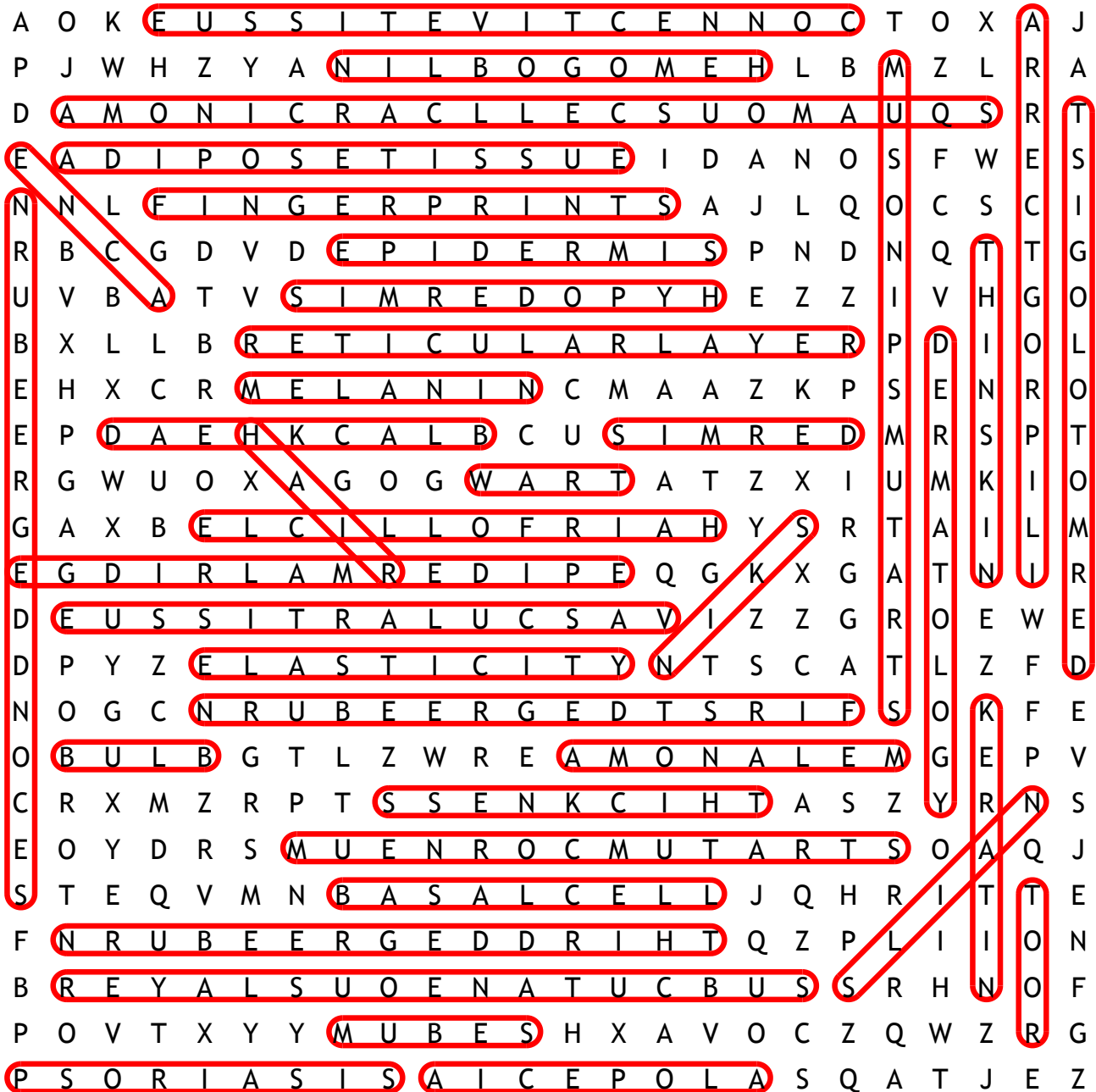

SQUAMOUS CELL CARCINOMA
 FIRST DEGREE BURN
 RETICULAR LAYER
 ADIPOSETISSEUE
 DERMATOLOGY
 HEMOGOBLIN
 BLACKHEAD
 MELANIN
 SEBUM
 ROOT

SECOND DEGREE BURN
 SUBCUTANEOUSLAYER
 STRATUM CORNEUM
 ARRECTGORPILI
 ELASTICITY
 EPIDERMIS
 MELANOMA
 KERATIN
 SKIN
 ACNE

CONNECTIVE TISSUE
 STRATUM SPINOSUM
 EPIDERMALRIDGE
 FINGERPRINTS
 HYPODERMIS
 PSORIASIS
 ALOPECIA
 DERMIS
 HAIR
 WART

THIRD DEGREE BURN
 VASCULAR TISSUE
 DERMOTOLOGIST
 HAIRFOLLICLE
 BASAL CELL
 THICKNESS
 THINSKIN
 NAILS
 BULB