Name: _____

Date: _____

SKIN AND BODY MEMBRANES



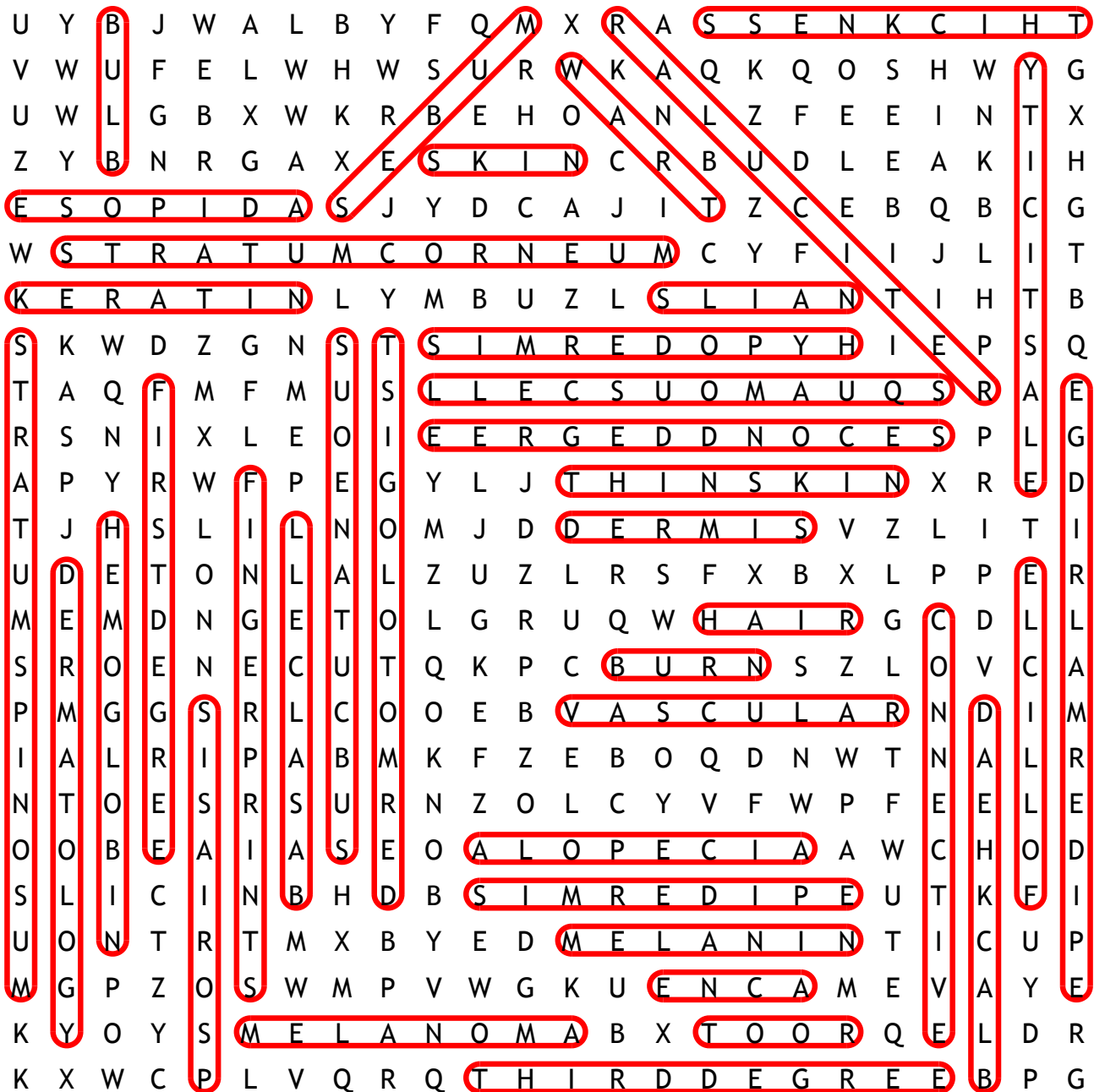

STRATUM SPINOSUM

SQUAMOUS CELL

DERMATOLOGY

HEMOGLOBIN

BLACKHEAD

THINSKIN

NAILS

HAIR

STRATUM CORNEUM

FINGERPRINTS

CONNECTIVE

RETICULAR

VASCULAR

ADIPOSE

SEBUM

ACNE

EPIDERMAL RIDGE

FIRST DEGREE

ELASTICITY

EPIDERMIS

MELANOMA

MELANIN

SKIN

ROOT

DERMATOLOGIST

THIRD DEGREE

HYPODERMIS

PSORIASIS

ALOPECIA

KERATIN

BURN

WART

SECOND DEGREE

SUBCUTANEOUS

BASAL CELL

THICKNESS

FOLLICLE

DERMIS

BULB