Name:	Date:
-------	-------

## Pelvis and Hip

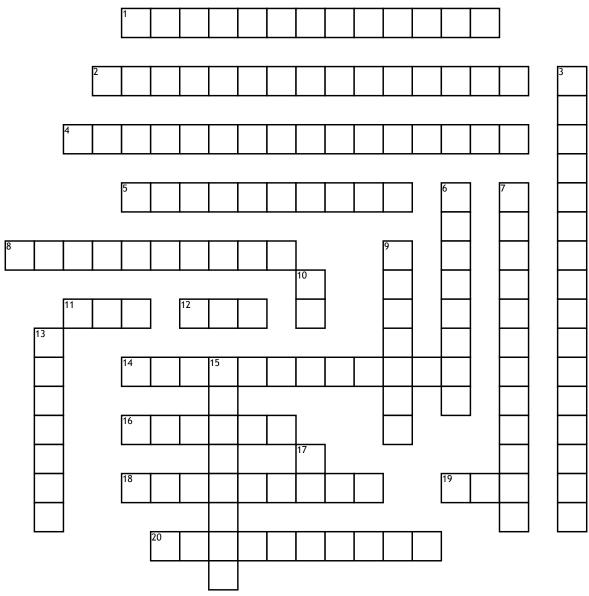

## **Across**

- **1.** An intertrochanteric hip fracture is also known as \_\_\_\_\_.
- **2.** A femoral shaft hip fracture is also known as \_\_\_\_\_.
- **4.** This type of hip replacement replaces the femoral head only.
- **5.** One initial exercise for total hip replacement.
- 8. For a total hip replacement, transfer into bed toward \_\_\_\_\_ side.
- **11.** Coxa valga angle of inclination of the hip is defined as greater than \_\_\_\_\_ degrees.
- **12.** Coxa vara angle of inclination of the hip is defined as less than \_\_\_\_\_ degrees.
- **14.** Normal angle of \_\_\_\_\_ of the hip is 120-135 degrees.

- **16.** 2 main functions of the \_\_\_\_\_ ar to connect the legs to the body and to dissipate forces.
- **18.** A leg length discrepancy could lead to \_\_\_\_\_.
- **19.** One physical therapy concern for hip fracture.
- **20.** A total hip replacement replaces components of femoral head and

## **Down**

- **3.** Pediatric self-limiting degeneration of femoral head due to avascular necrosis.
- **6.** Special test for congenital dislocation of the hip or developmental displasia.
- 7. Another name for total hip replacement is total hip

- 9. For a THR posterolateral approach, one precaution is to avoid hip \_\_\_\_\_ > 80-90 degrees.
- 10. For a THR anterolateral approach, one precaution is to avoid combined position of hip flexion, abd, and \_\_\_\_\_
- 13. Osteogenesis imperfecta is characterized by \_\_\_\_\_ bones.
- 15. For a total hip replacement, transfer out of bed toward \_\_\_\_\_side.
- **17.** One possible treatment for ischiogluteal bursitis.